**Knee flexed; anterior view with anterior part of capsule and patella removed**





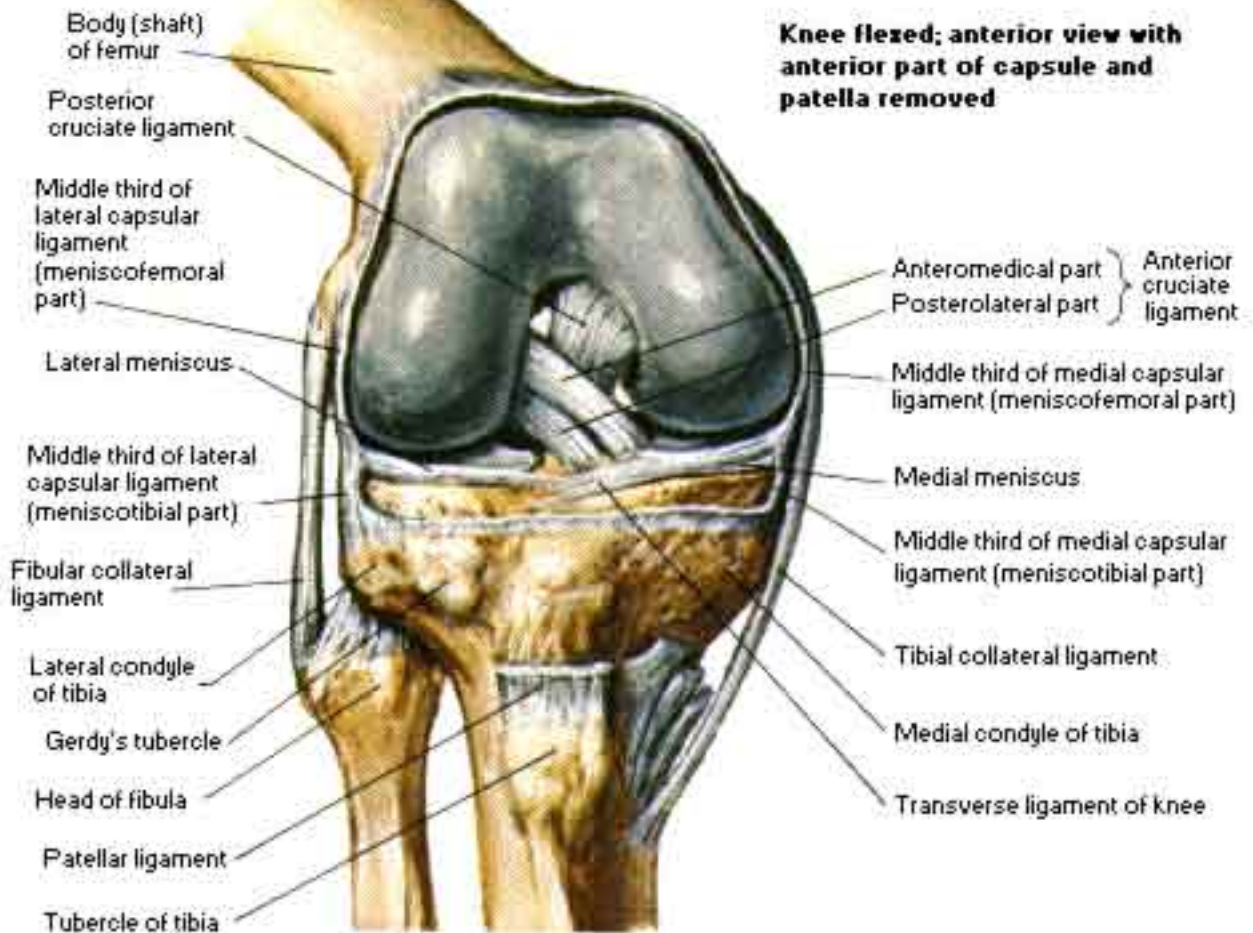

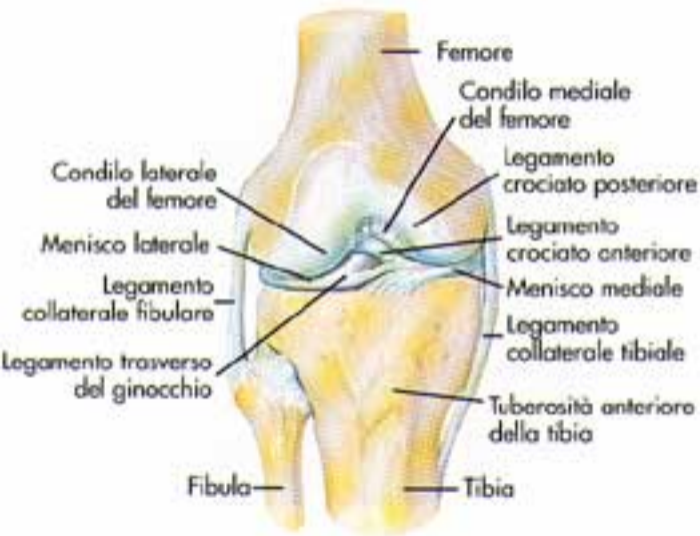

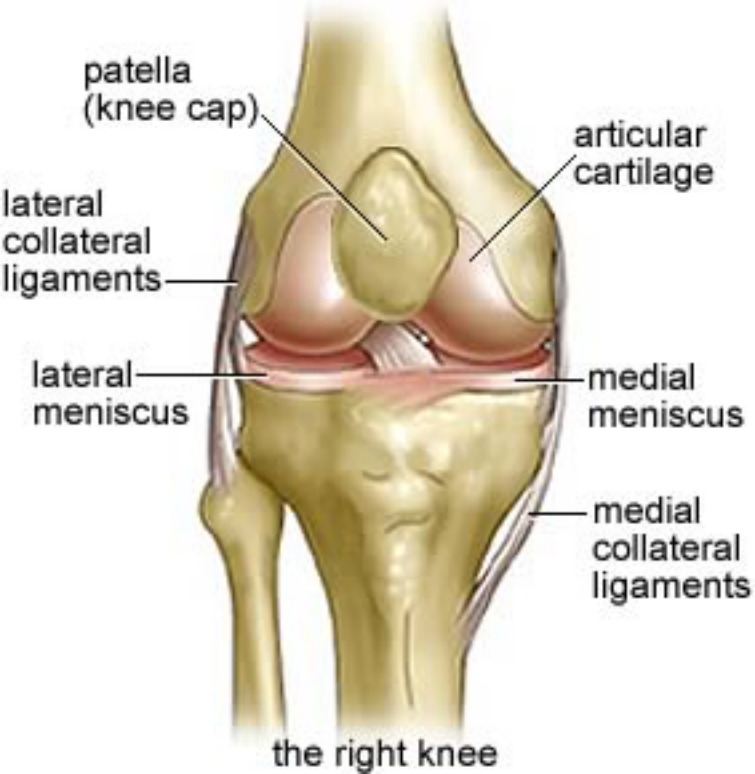

anterior  
cruciate  
ligament  
(ACL)

posterior  
cruciate  
ligament  
(PCL)

lateral  
meniscus

medial  
meniscus







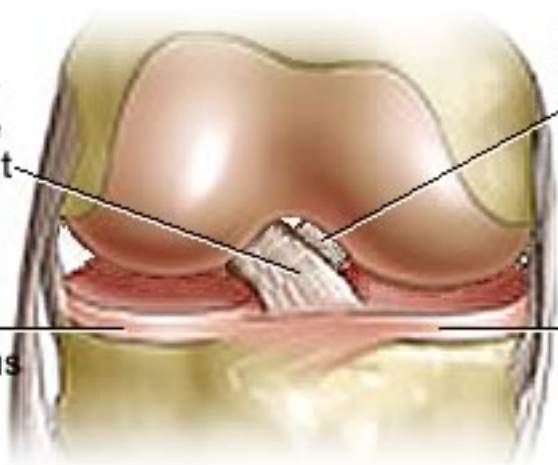

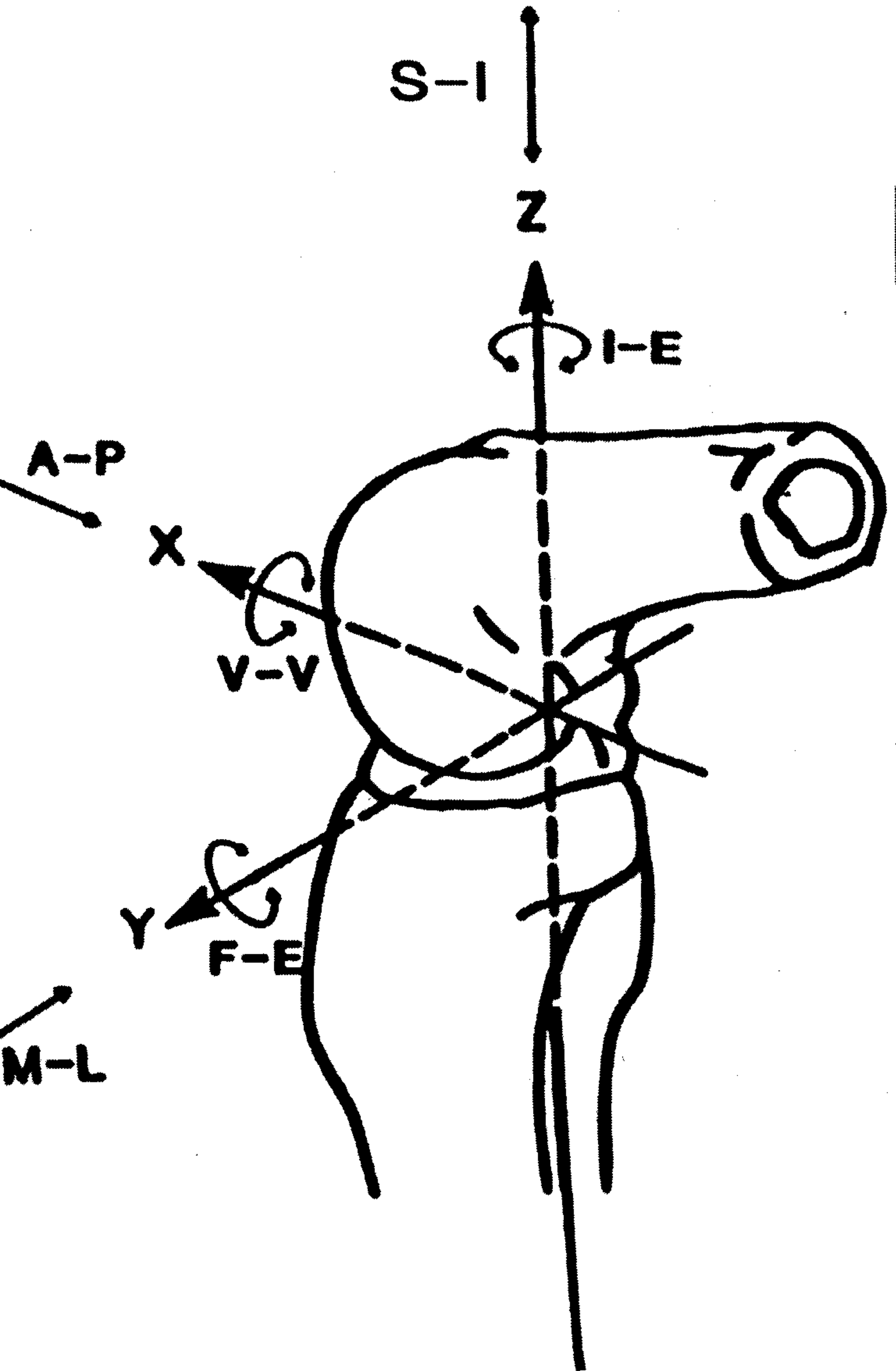

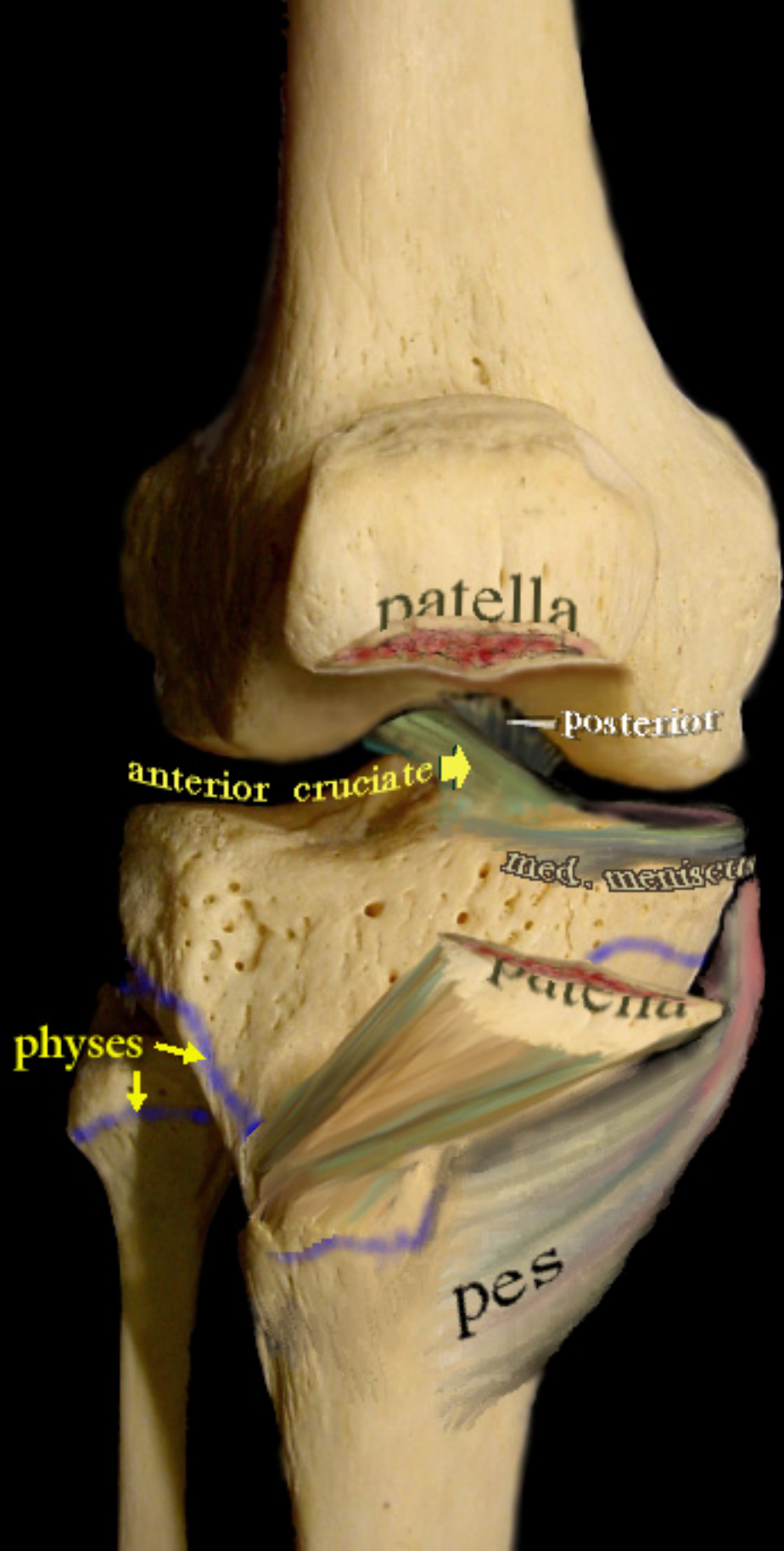

**Lateral Collateral Ligament**

**Femur**

**Articular Cartilage**

**Patella**

**Anterior Cruciate Ligament**

**Medial Collateral Ligament**

**Lateral Meniscus**

**Posterior Cruciate Ligament**

**Tibia**



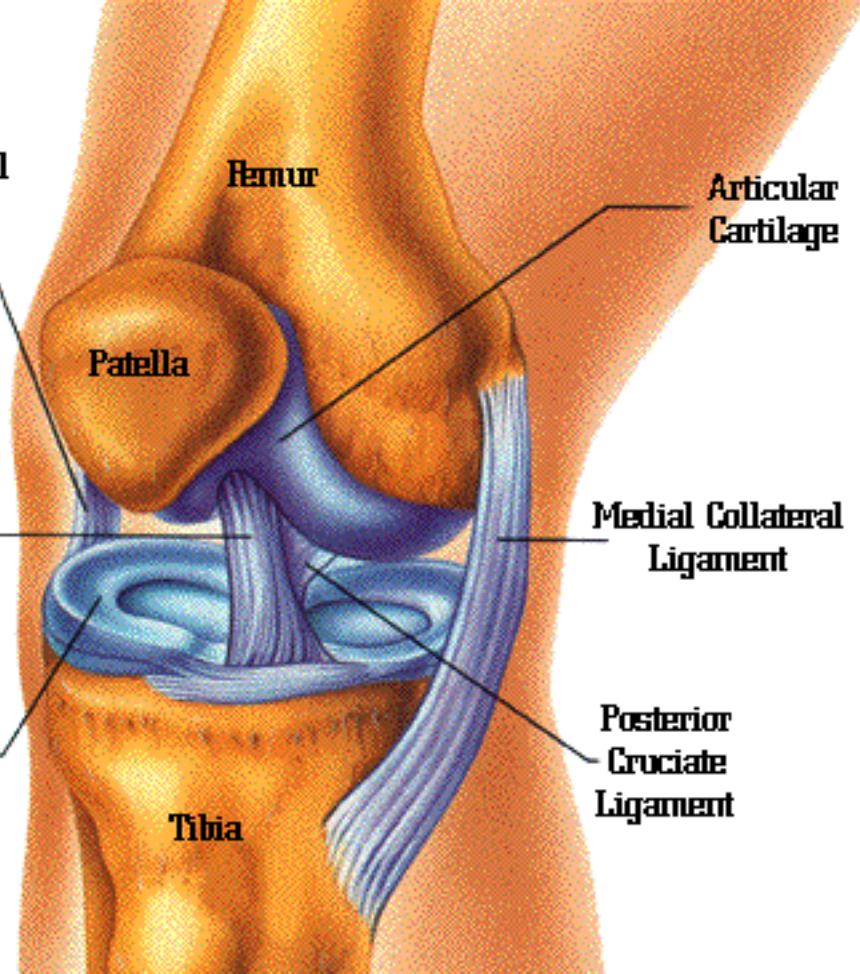

FEMUR

ANTERIOR  
CRUCIATE  
LIGAMENT

POSTERIOR  
CRUCIATE  
LIGAMENT

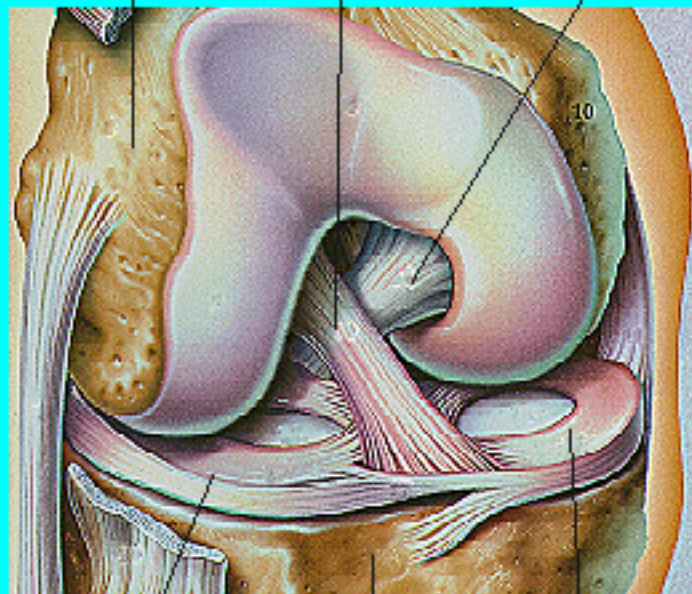

LATERAL  
MENISCUS

TIBIA

MEDIAL  
MENISCUS





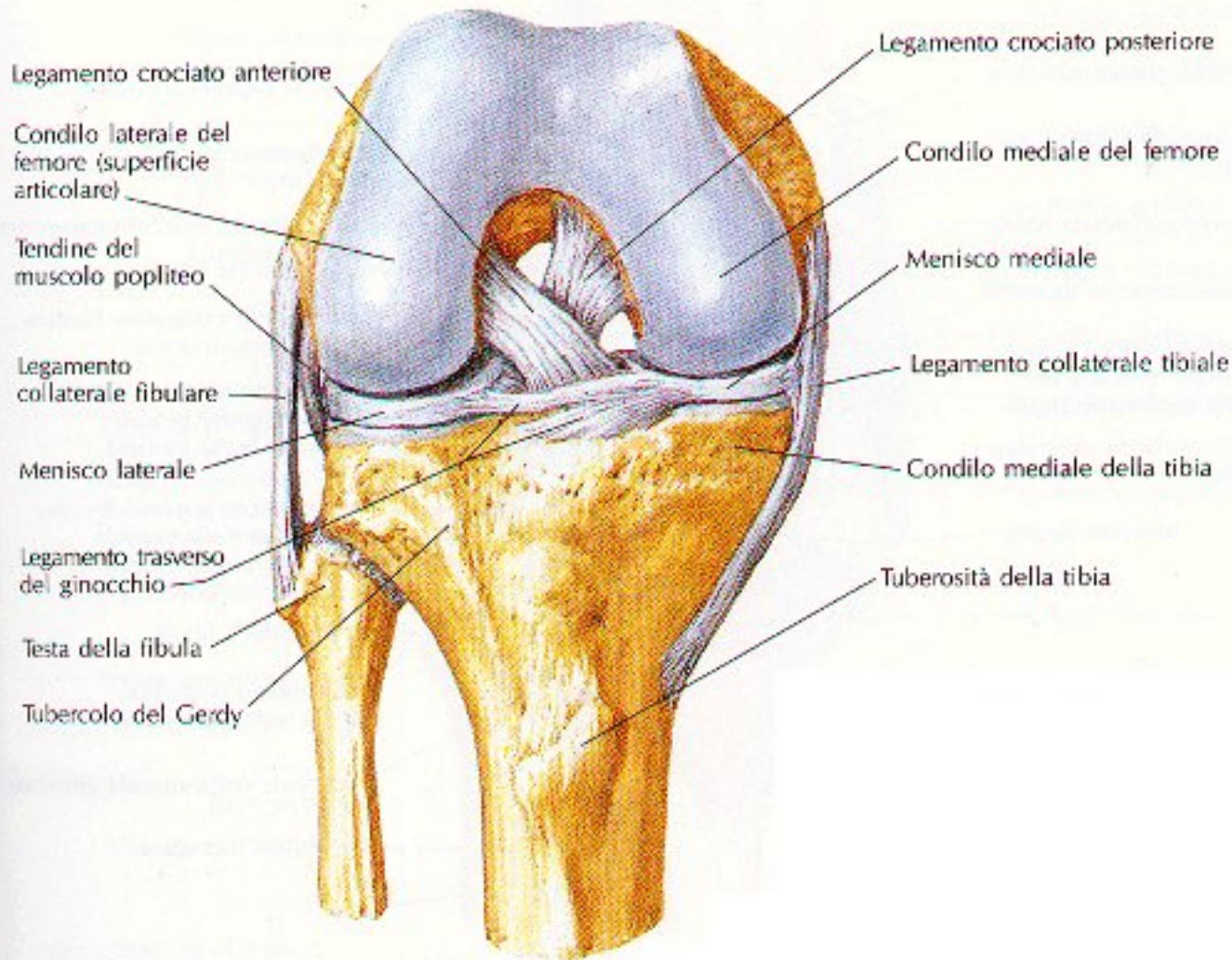

# Lateral View of the Knee



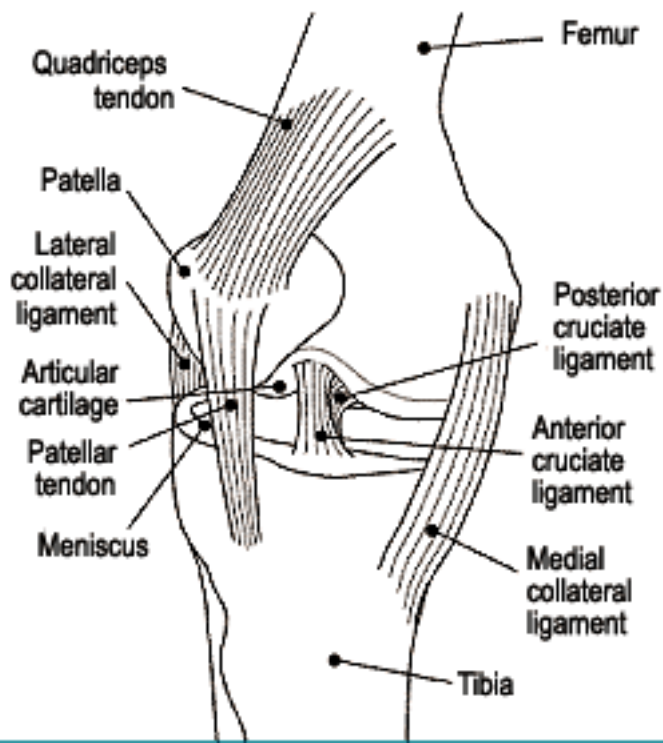

## Anterior Knee

Lateral  
Meniscus

Medial  
Meniscus

Anterior  
Cruciate  
Ligament

